



Initial surgery and implant placement performed elsewhere

R
MH



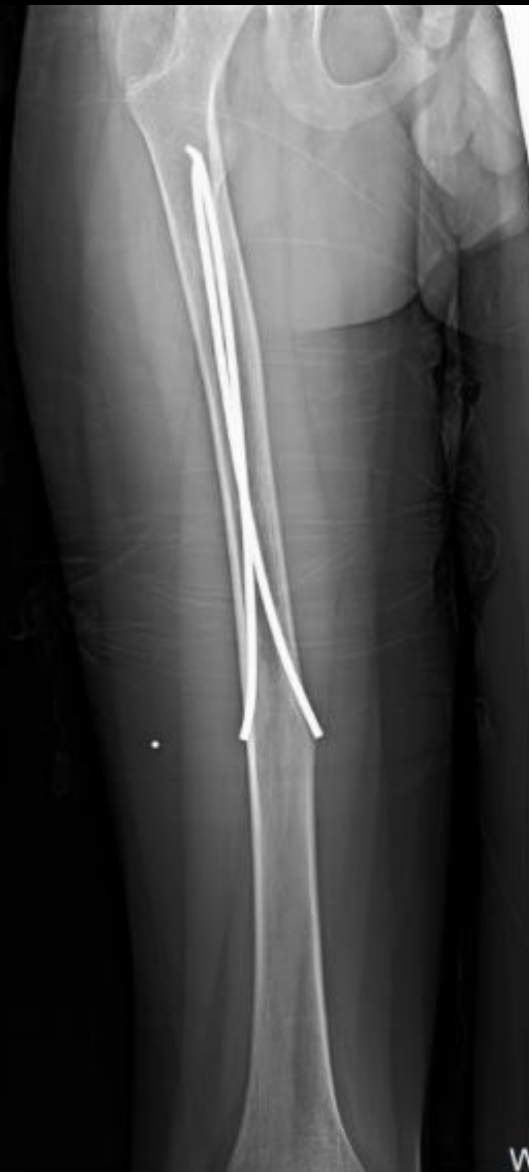

W 4095 L 2047 DGM

R
MH



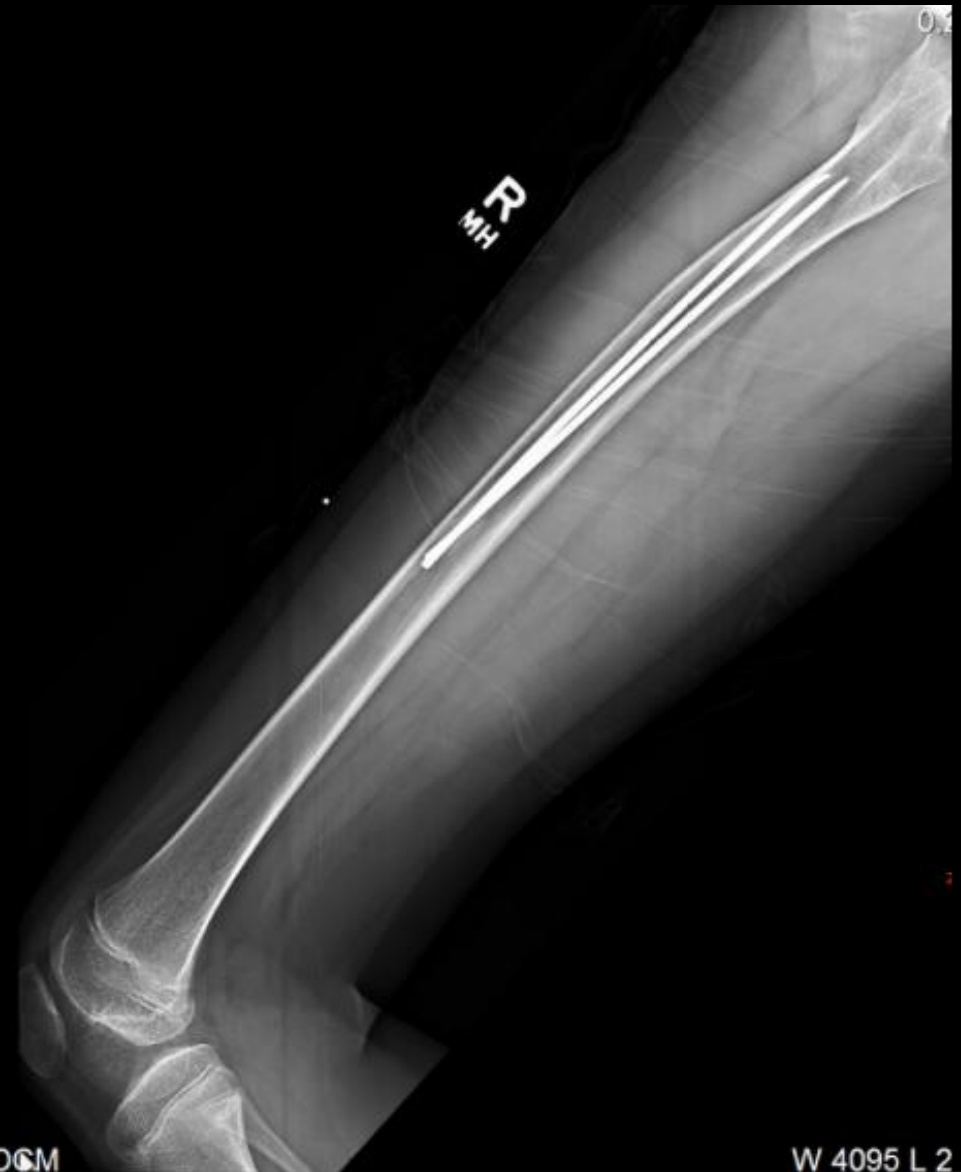

W 4095 L 2

4 years later with significant proximal nail migration
Now at level of mid-thigh