Arthroscopic Medial Meniscal Repair

John A. Schlechter, DO, FAOAO

17 yo Female Right knee injury

Bucket handle tear of the medial meniscus

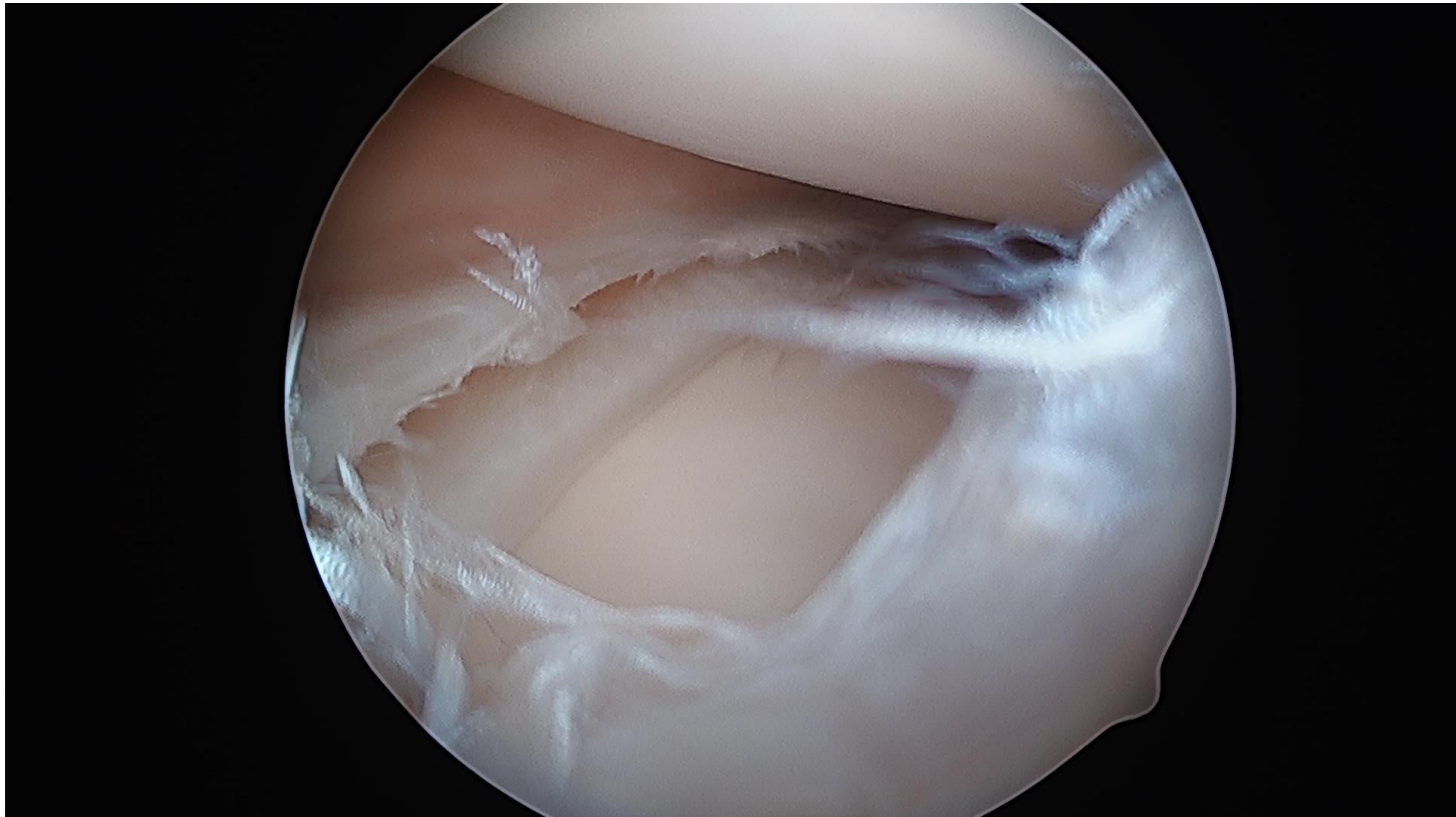

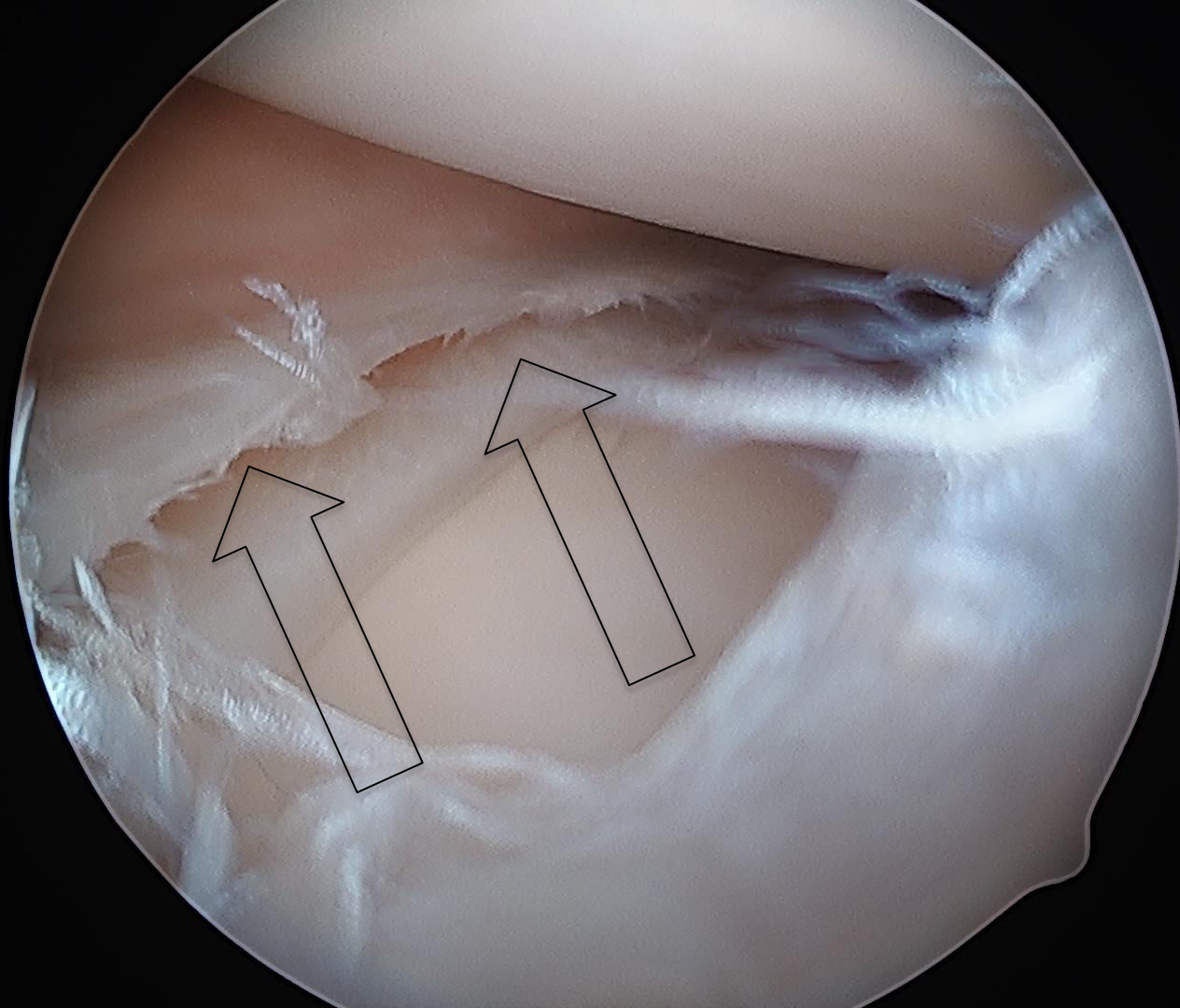

Torn Medial Meniscus
Arrows indicate where meniscus should be attached



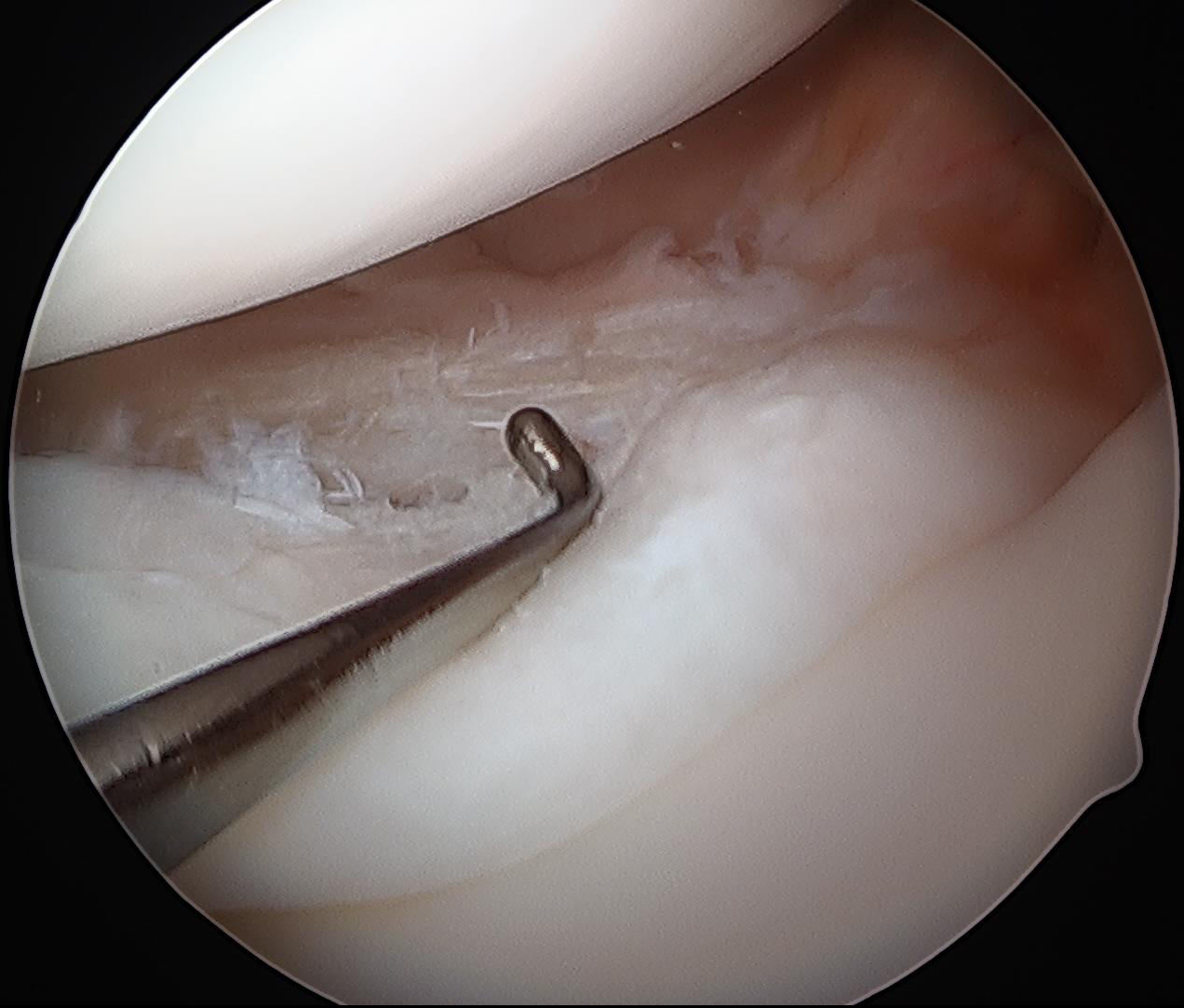

Torn Medial Meniscus



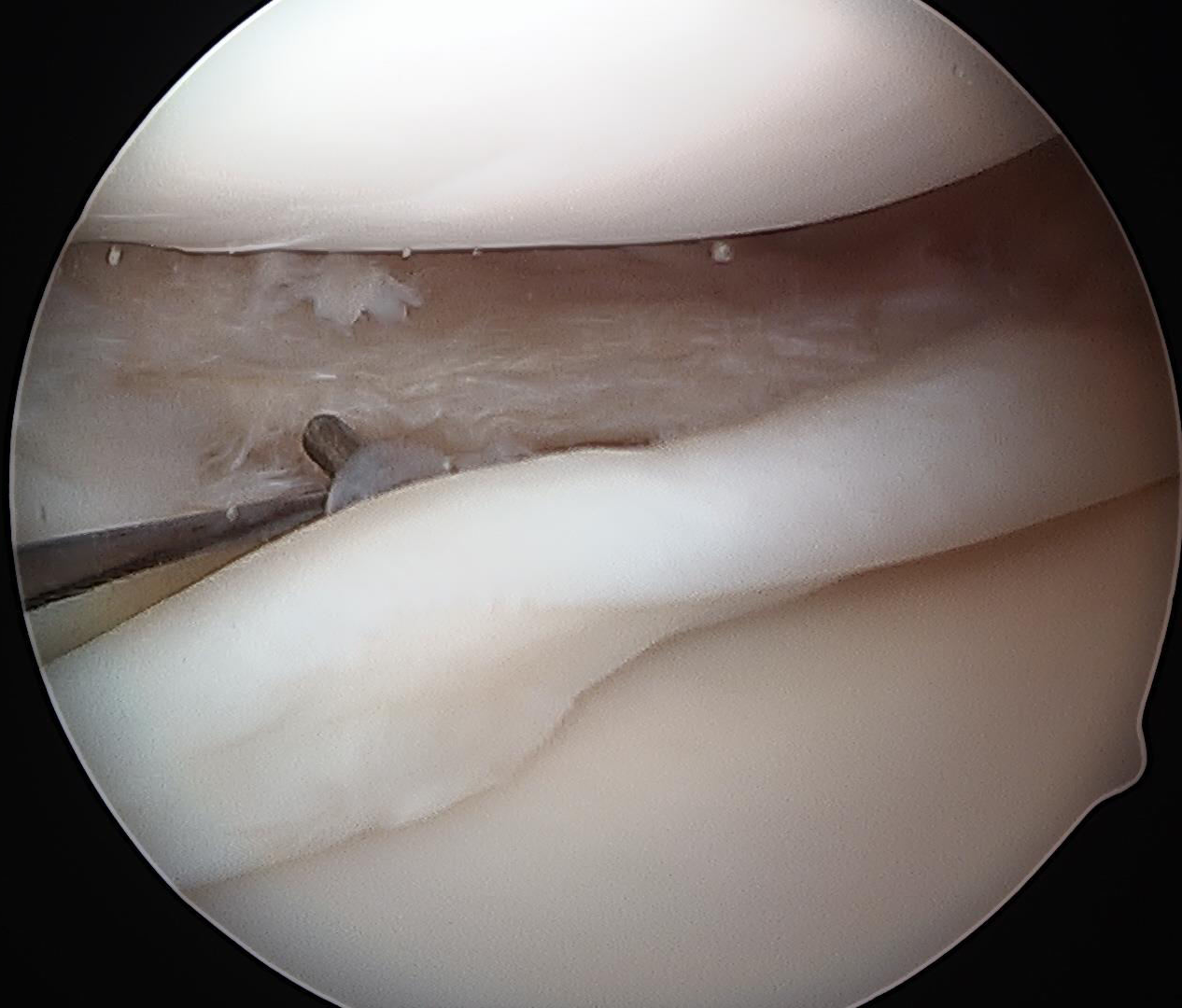

Torn Medial Meniscus



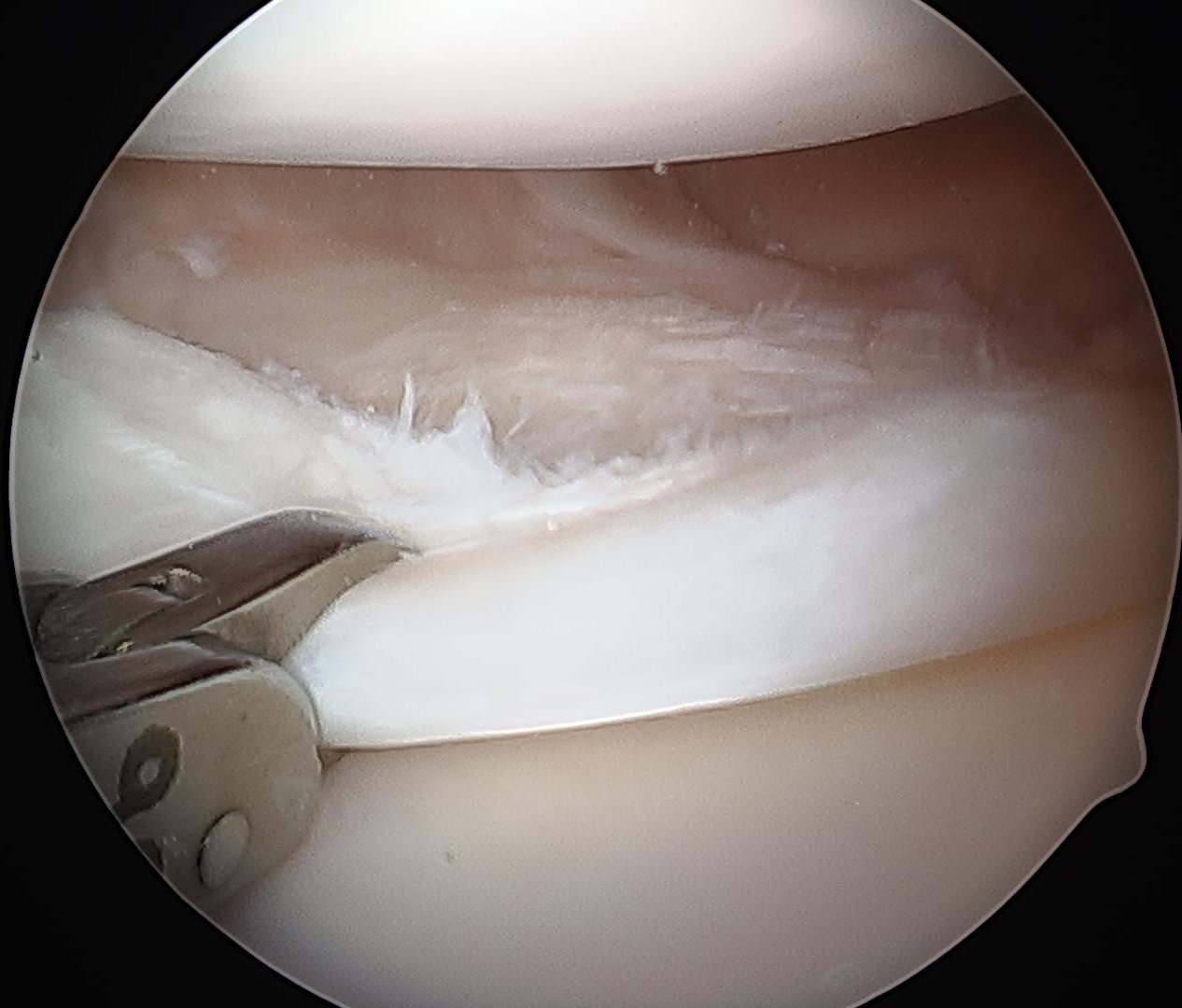

Torn Medial Meniscus



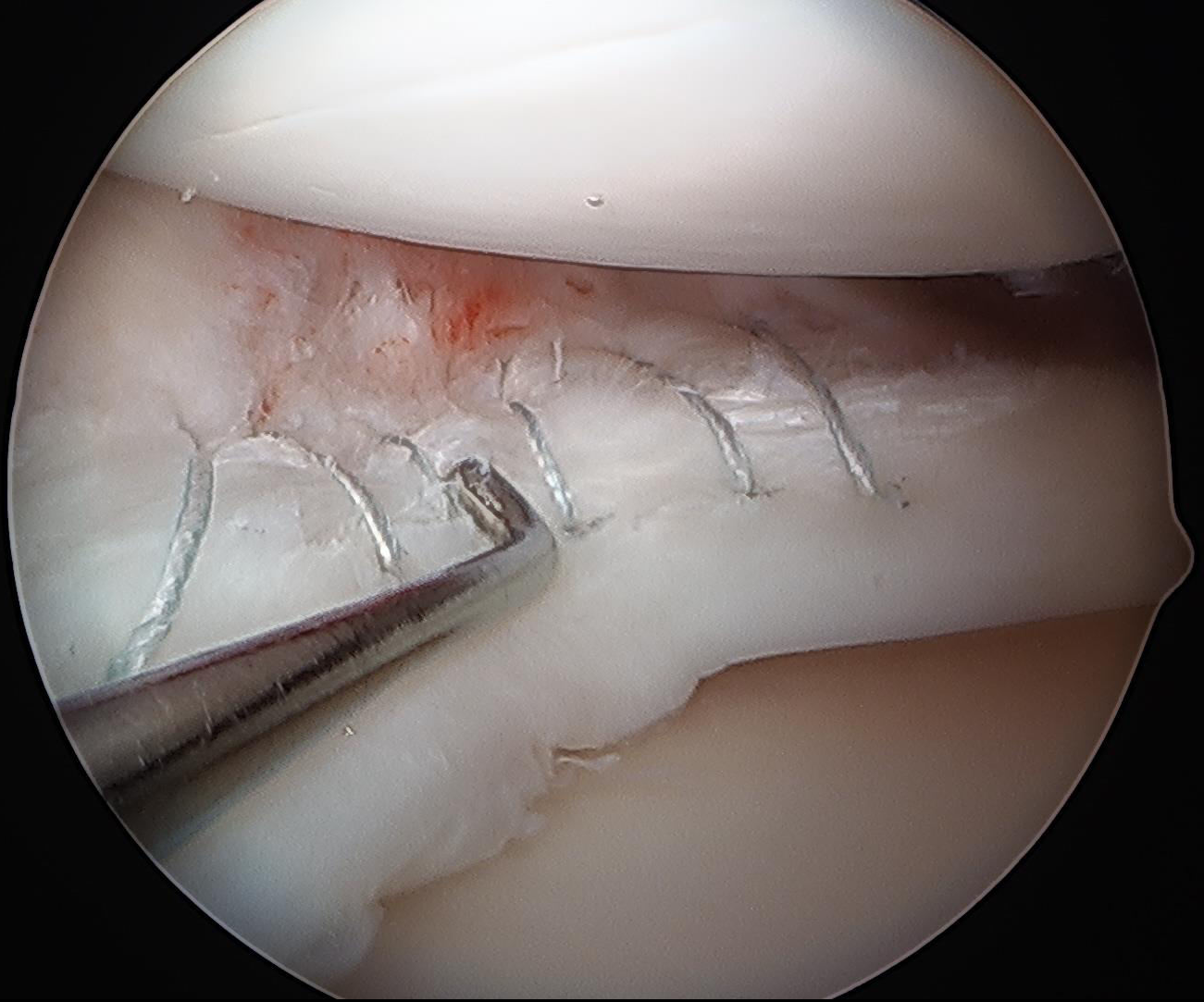

Medial Meniscal Repair



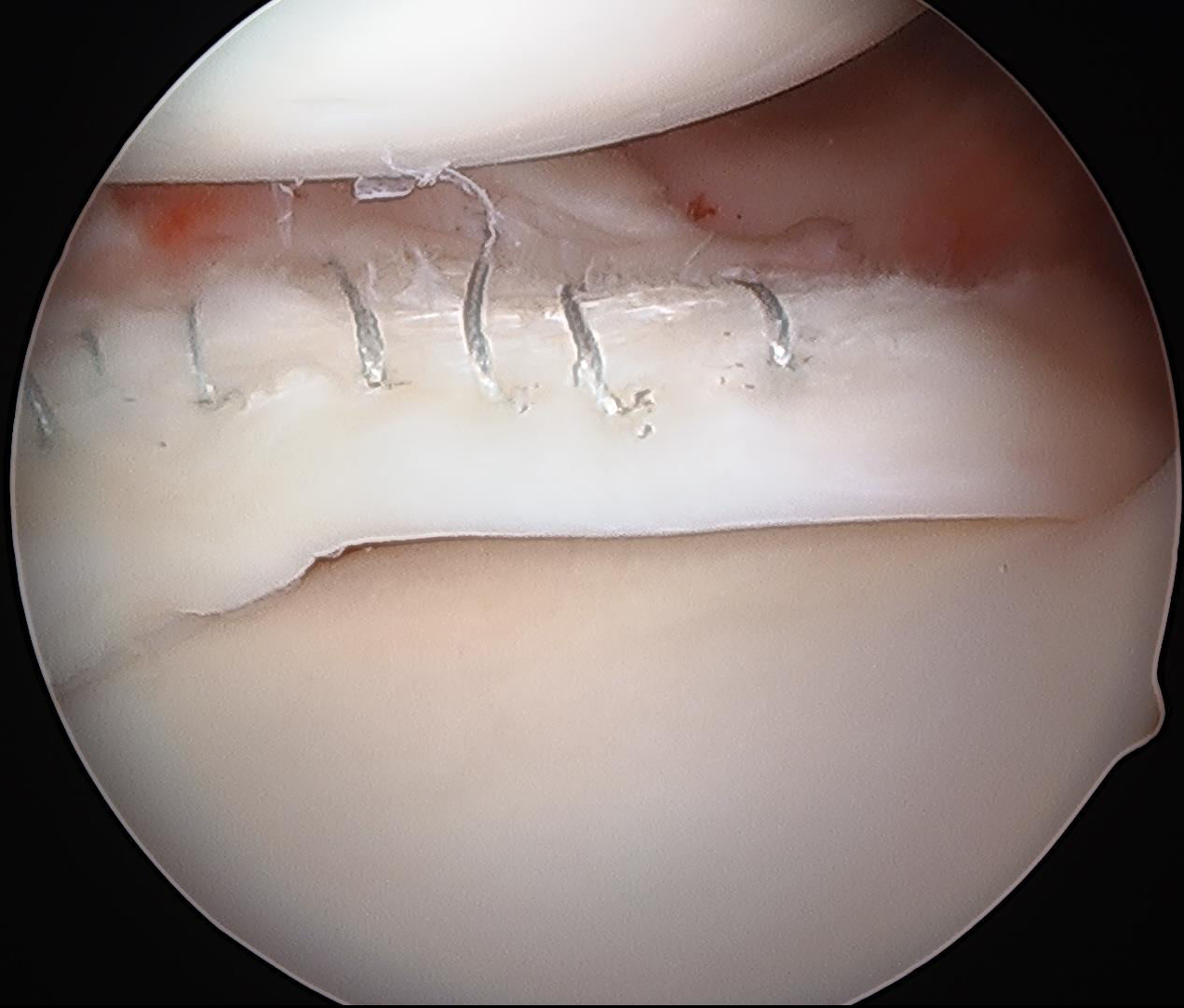

Medial Meniscal Repair



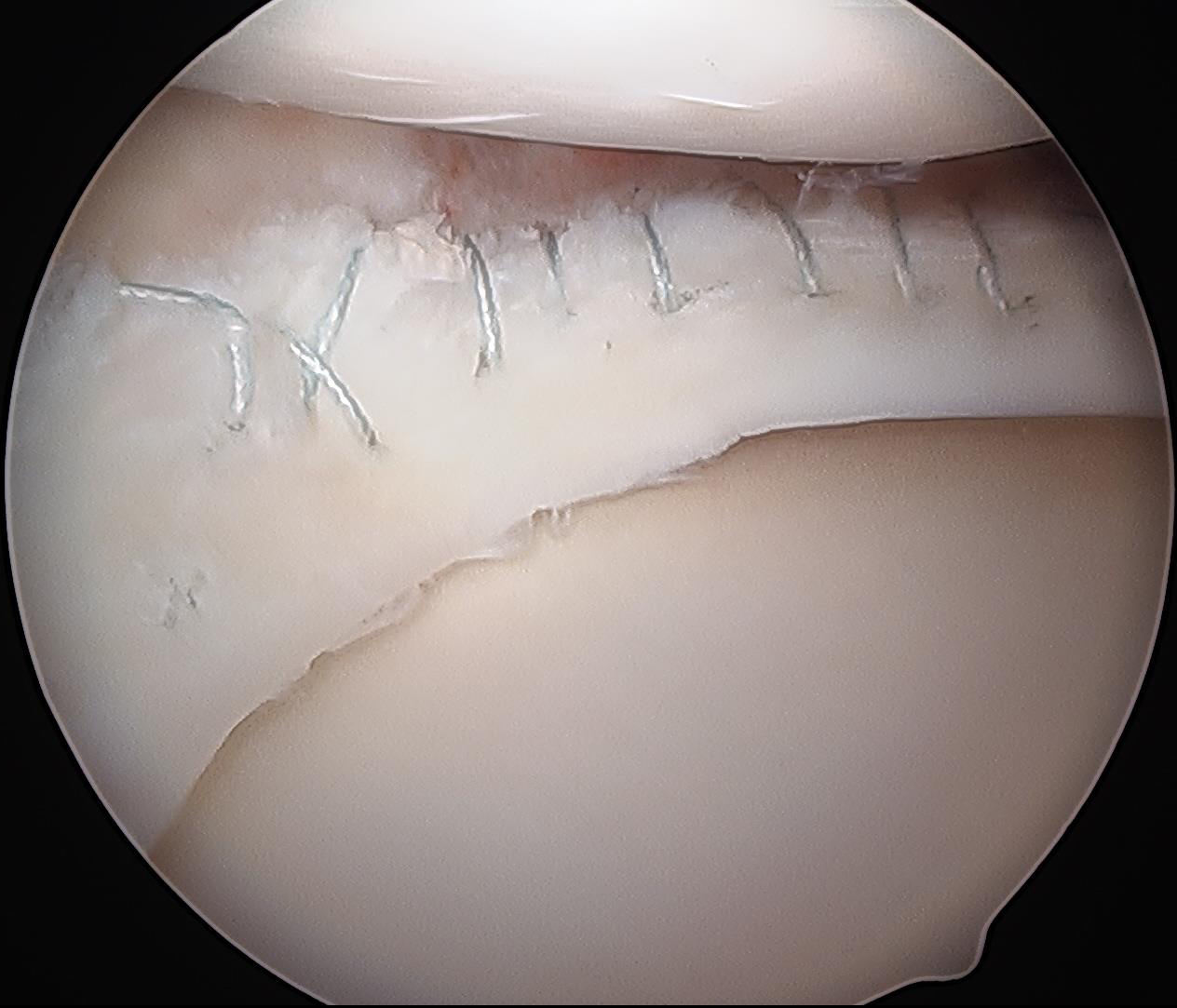

Medial Meniscal Repair



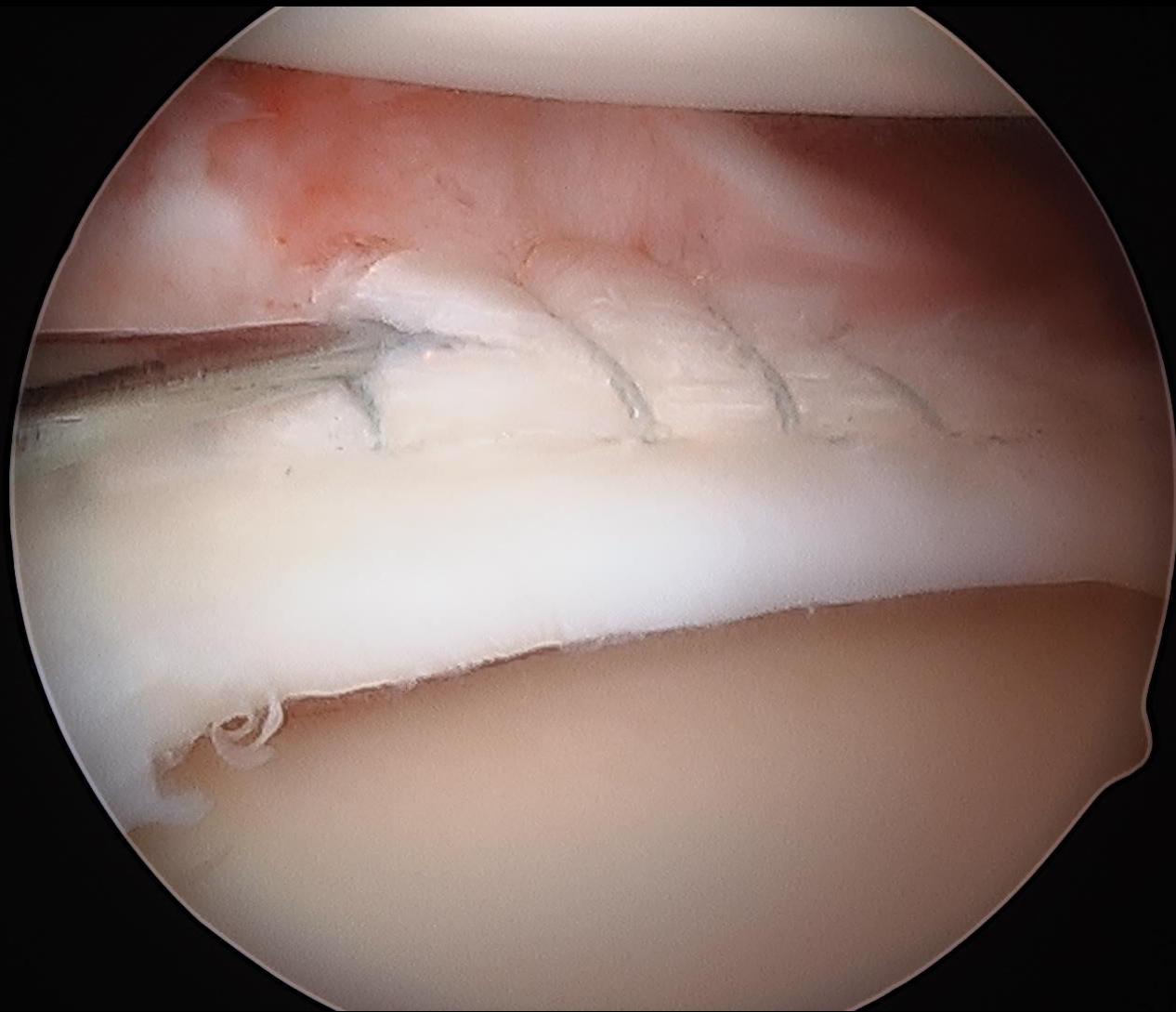

Medial Meniscal Repair



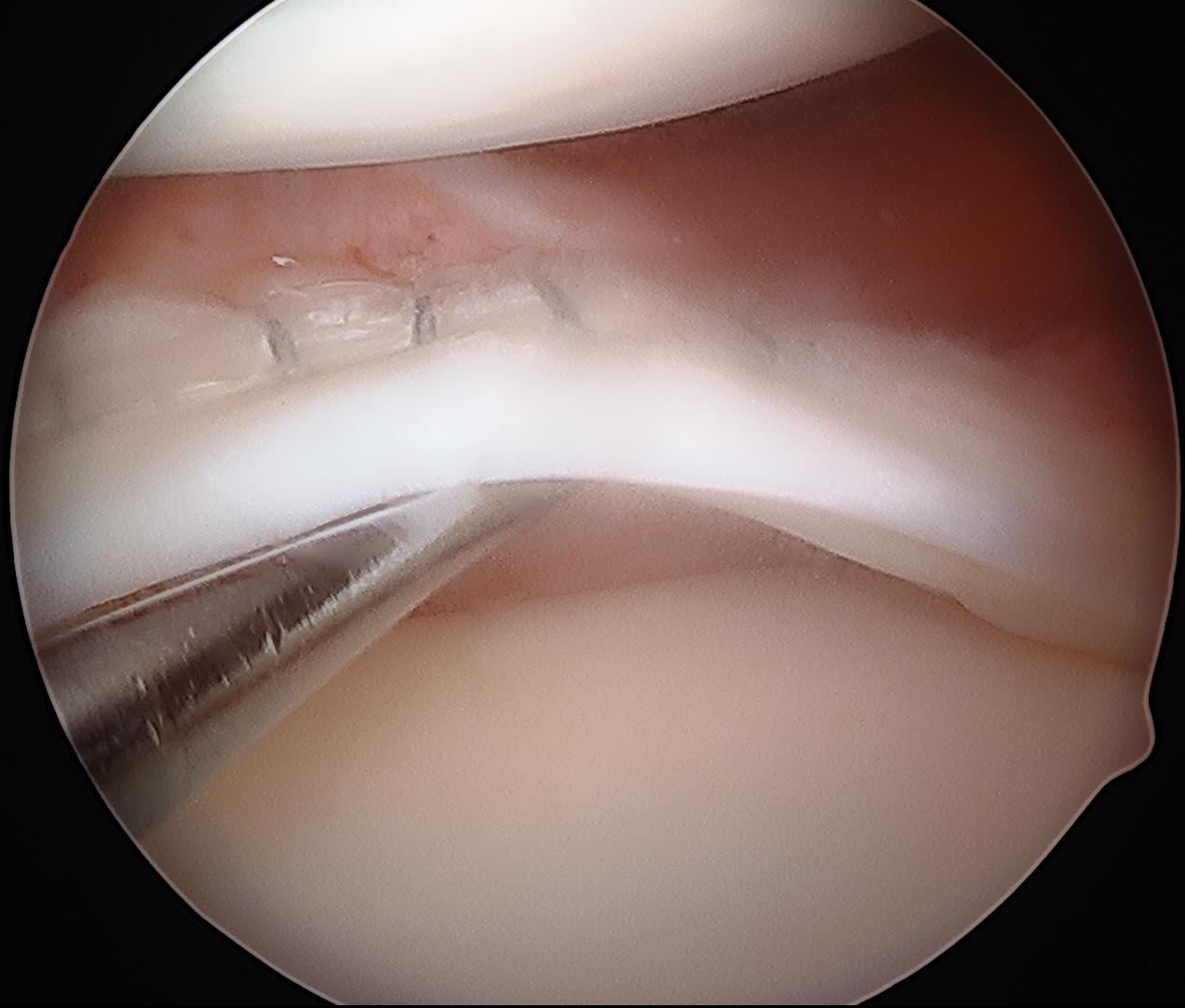

Medial Meniscal Repair